

Shoulder Coil

1. acromion
2. clavicle
3. acromioclavicular joint
4. trapezius muscle

肩线圈

1. 肩峰
2. 锁骨
3. 肩锁关节
4. 斜方肌



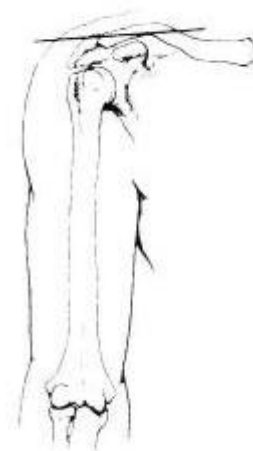

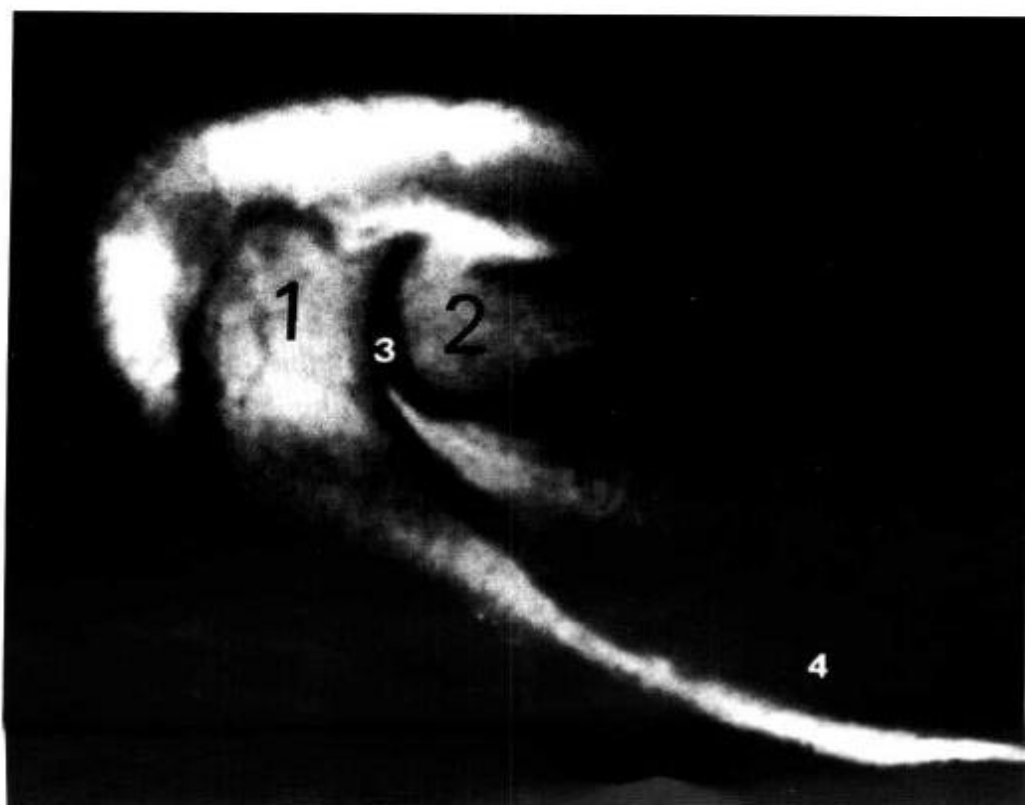

Lateral: 外侧

SE 500/20

Medial: 内侧

Shoulder Coil

1. superior humeral head
2. clavicle
3. scapular spine
4. deltoid muscle
5. supraspinatus muscle
6. infraspinatus muscle
7. trapezius muscle

肩线圈

1. 上肱骨头
2. 锁骨
3. 肩胛冈
4. 三角肌
5. 冈上肌
6. 冈下肌
7. 斜方肌



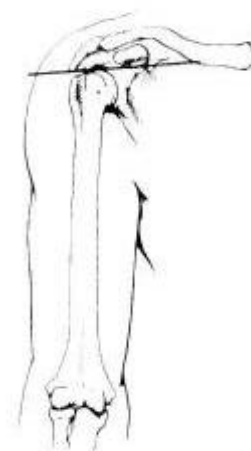

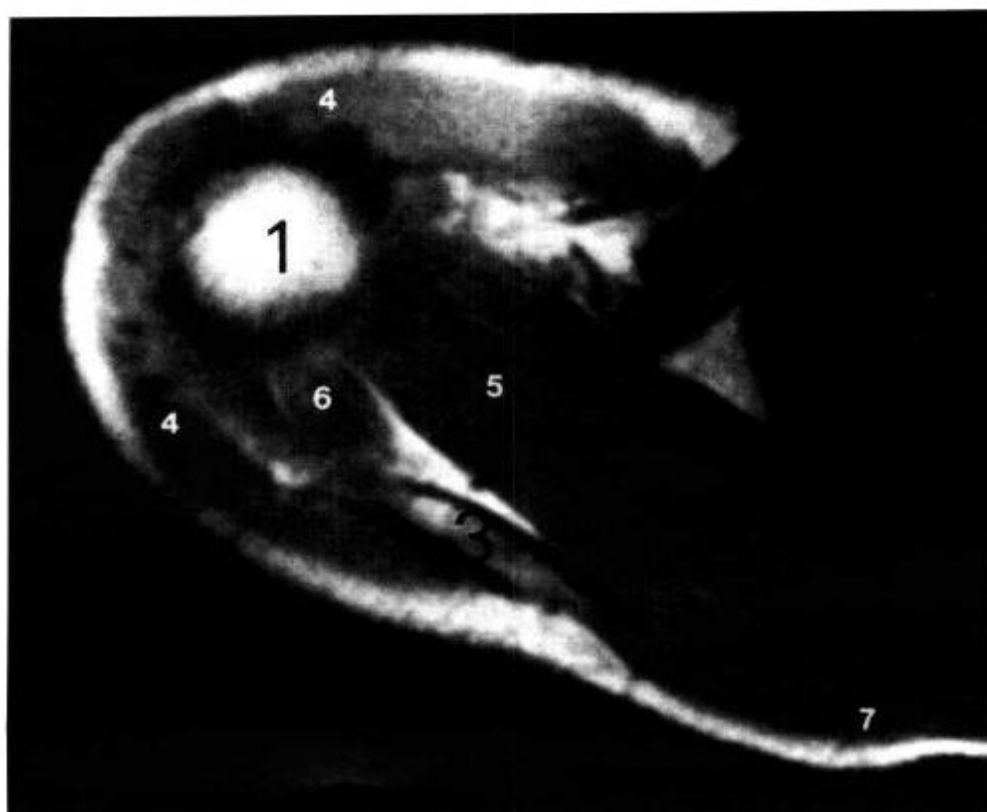

Lateral 外侧

SE 500/20

Medial 内侧

Shoulder Coil

1. humeral head
2. coracoid
3. scapular spine
4. deltoid muscle
5. infraspinatus muscle
6. supraspinatus muscle
7. subclavius muscle

肩线圈

1. 肱骨头
2. 喙突
3. 肩胛区
4. 三角肌
5. 冈下肌
6. 冈上肌
7. 锁骨下肌



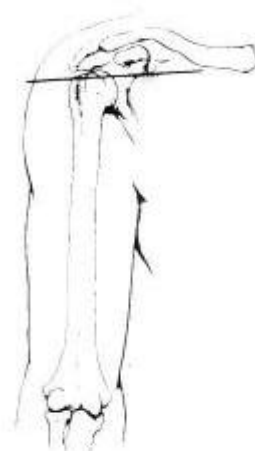

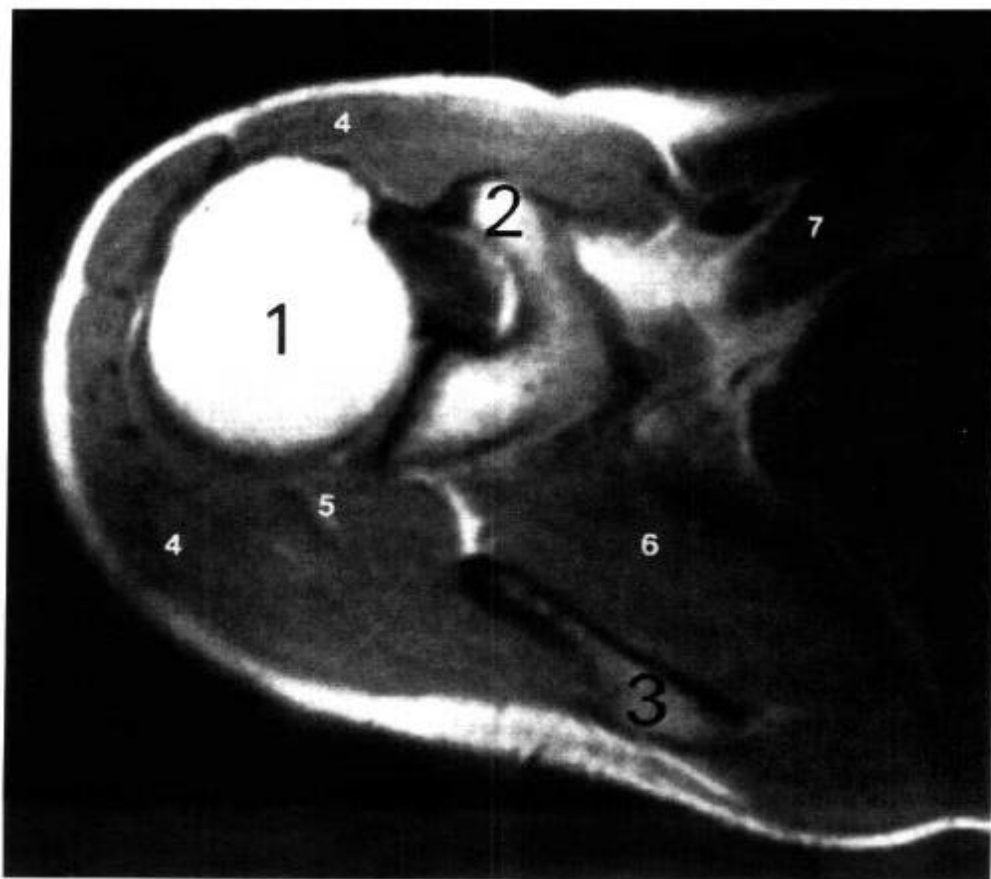

Lateral 外侧

SE 500/20

Medial 内侧

Shoulder Coil

1. humeral head
2. glenoid
3. biceps tendon
4. deltoid muscle
5. infraspinatus muscle
6. subscapularis muscle
7. coracobrachialis muscle

肩线圈

1. 肱骨头
2. 肩关节盂
3. 二头肌腱
4. 三角肌
5. 冈下肌
6. 肩胛下肌
7. 喙肱肌



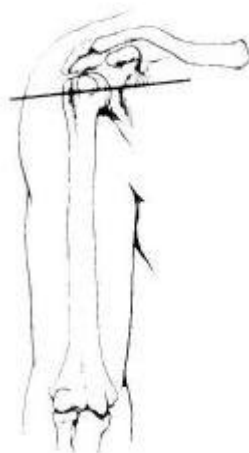

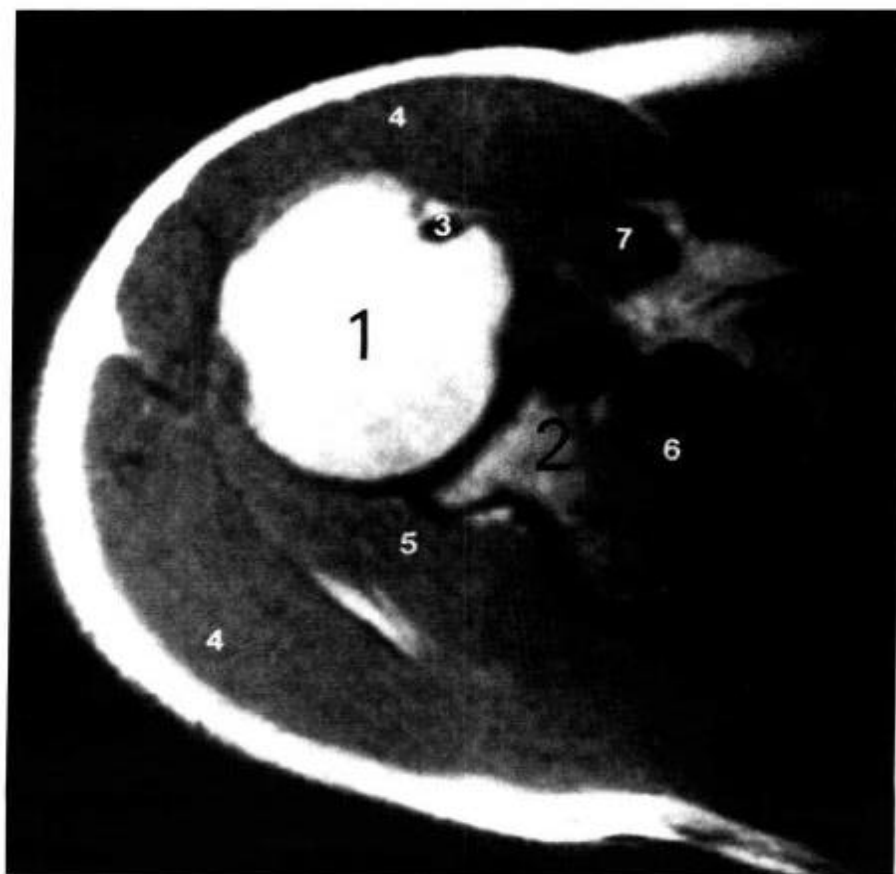

Lateral 外侧

SE 500/20

Medial 内侧

Shoulder Coil

1. deltoid muscle
2. trapezius muscle
3. clavicle
4. coracoid
5. lesser tuberosity
6. greater tuberosity
7. subscapularis muscle
8. supraspinatus muscle
9. biceps tendon

肩线圈

1. 三角肌
2. 斜方肌
3. 锁骨
4. 喙突
5. 肱骨小结节
6. 肱骨大结节
7. 肩胛下肌
8. 冈上肌
9. 二头肌腱



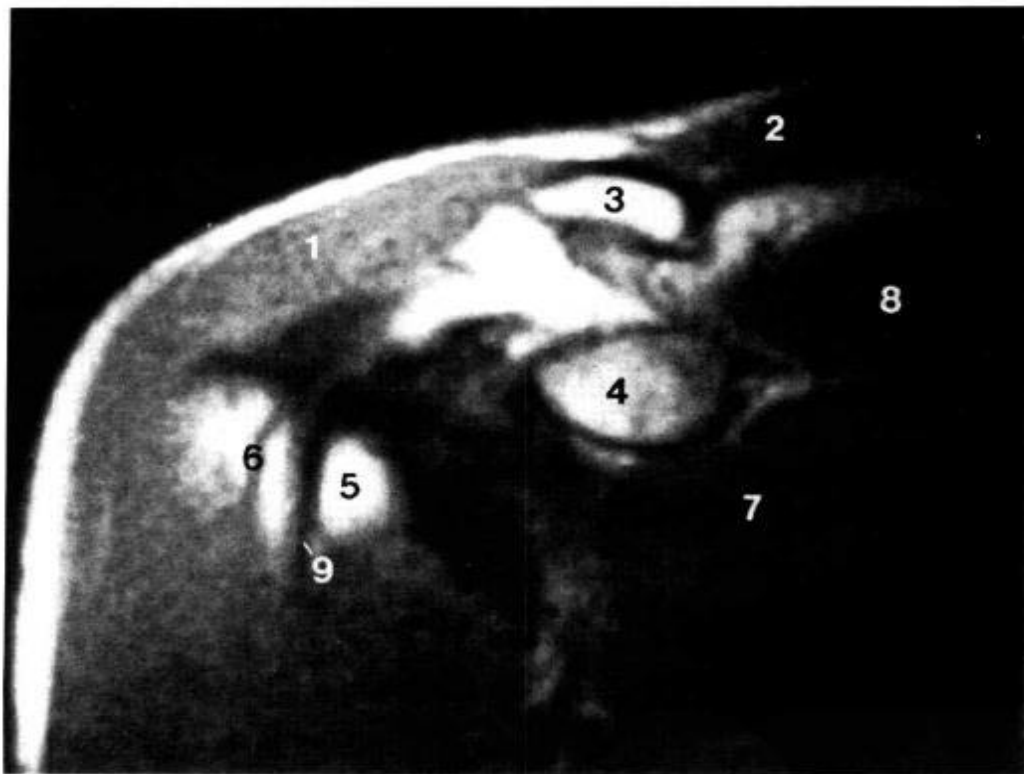

SE: 500/20

Shoulder Coil

1. acromion
2. clavicle
3. glenoid
4. deltoid muscle
5. supraspinatus muscle
6. supraspinatus tendon
7. subscapularis muscle
8. coracobrachialis muscle

肩线圈

1. 喙突
2. 锁骨
3. 肩关节盂
4. 三角肌
5. 冈上肌
6. 冈上肌腱
7. 肩胛下肌
8. 喙肱肌

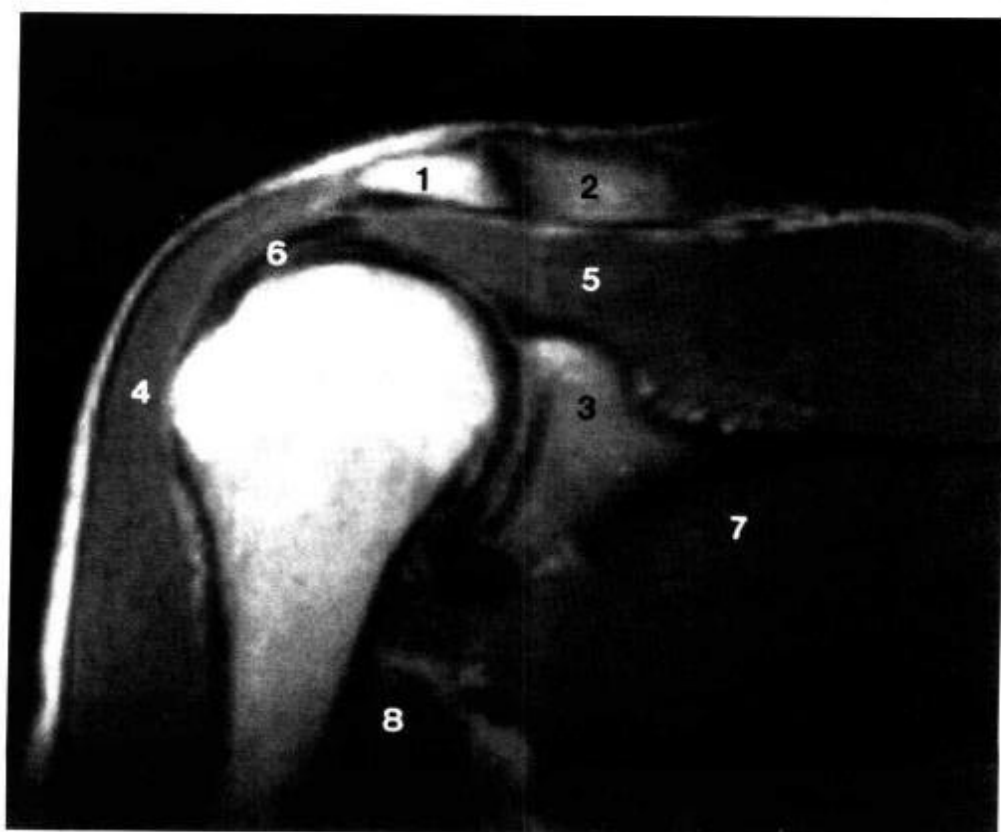

Shoulder Coil

1. acromion
2. glenoid
3. trapezius muscle
4. supraspinatus muscle
5. supraspinatus tendon
6. deltoid muscle
7. humeral head
8. teres major muscle
9. suprascapular artery and nerve

肩线圈

1. 肩峰
2. 肩关节盂
3. 斜方肌
4. 冈上肌
5. 冈上肌腱
6. 三角肌
7. 肱骨头
8. 大圆肌
9. 肩胛上动脉和神经



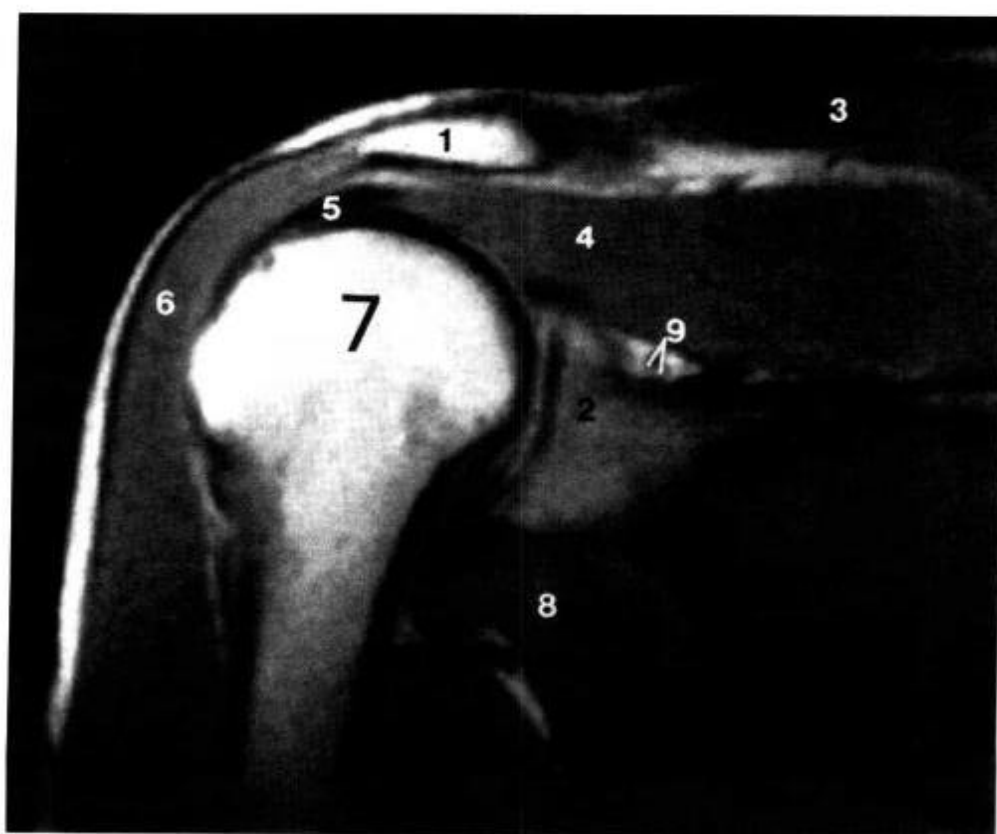

SC 500 /20

Shoulder Coil

1. acromion
2. humeral head
3. glenoid
4. trapezius muscle
5. supraspinatus muscle
6. deltoid muscle
7. inferior glenoid labrum

肩线圈

1. 肩峰
2. 肱骨头
3. 肩关节盂
4. 斜方肌
5. 冈上肌
6. 三角肌
7. 肩关节盂下唇



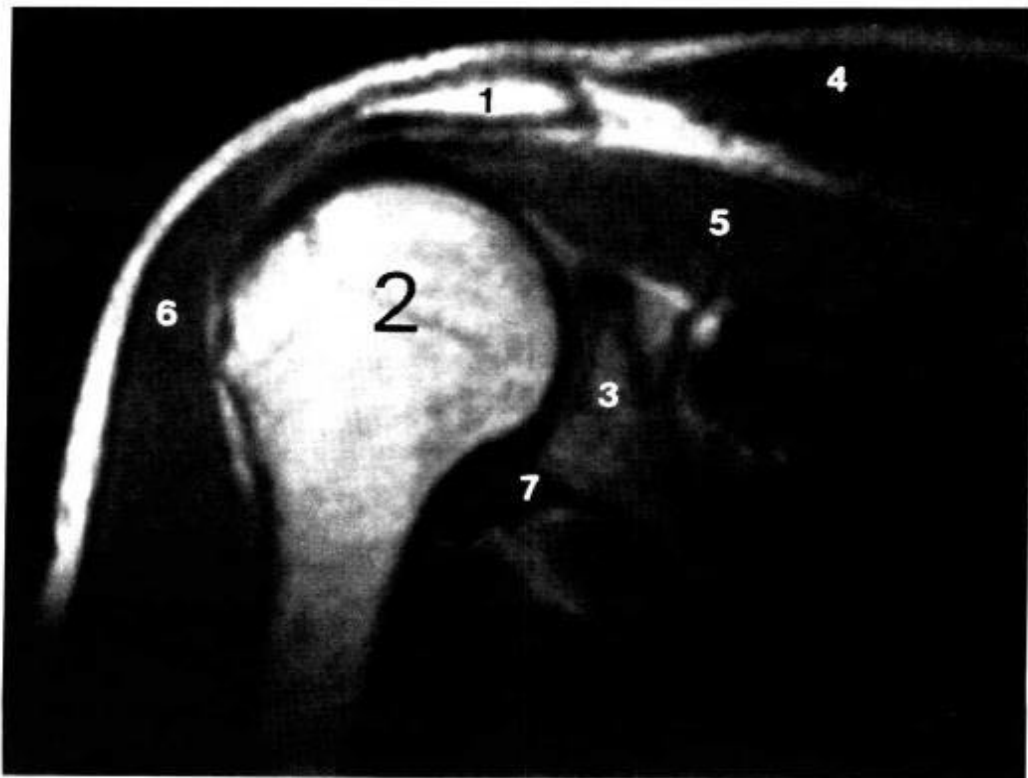

SE 500/20

Shoulder Coil

1. humeral head
2. supraspinatus tendon
3. infraspinatus tendon
4. deltoid muscle
5. teres minor muscle
6. teres major muscle
7. infraspinatus muscle

肩线圈

1. 肱骨头
2. 冈上肌腱
3. 冈下肌腱
4. 三角肌
5. 小圆肌
6. 大圆肌
7. 冈下肌



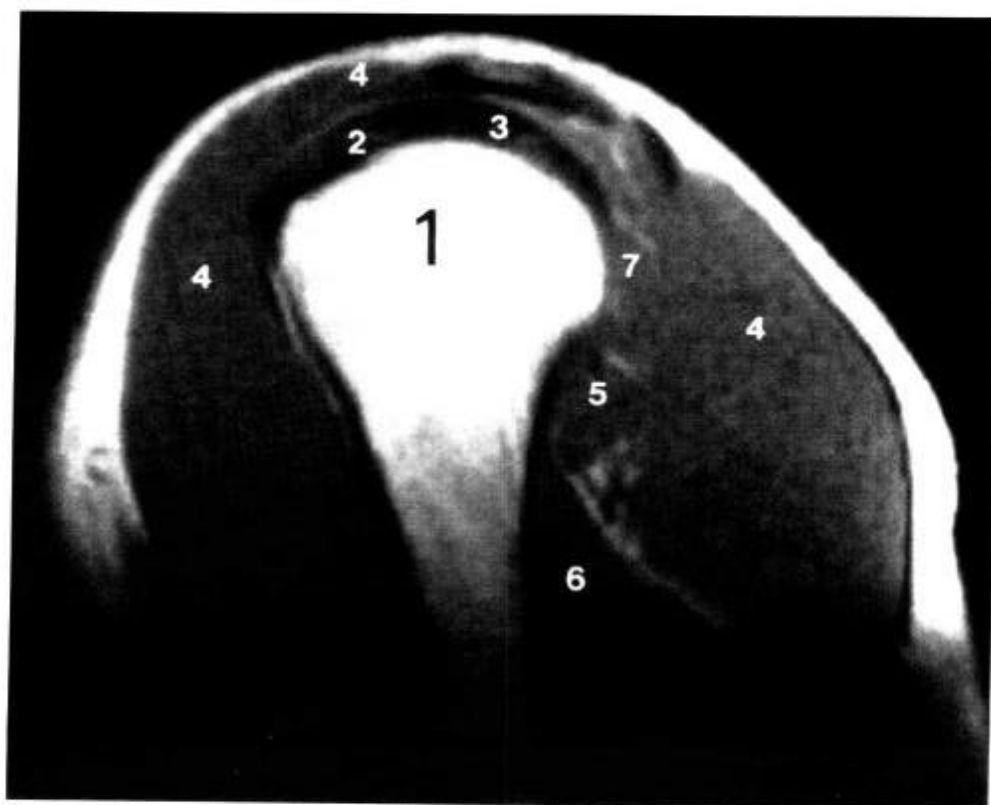

SE 500/20

Shoulder Coil

1. humeral head
2. acromion
3. deltoid muscle
4. supraspinatus muscle and tendon
5. infraspinatus muscle and tendon
6. biceps tendon
7. teres minor muscle
8. pectoralis major muscle

肩线圈

1. 肱骨头
2. 肩峰
3. 三角肌
4. 冈上肌和肌腱
5. 冈下肌和肌腱
6. 二头肌腱
7. 小圆肌
8. 胸大肌



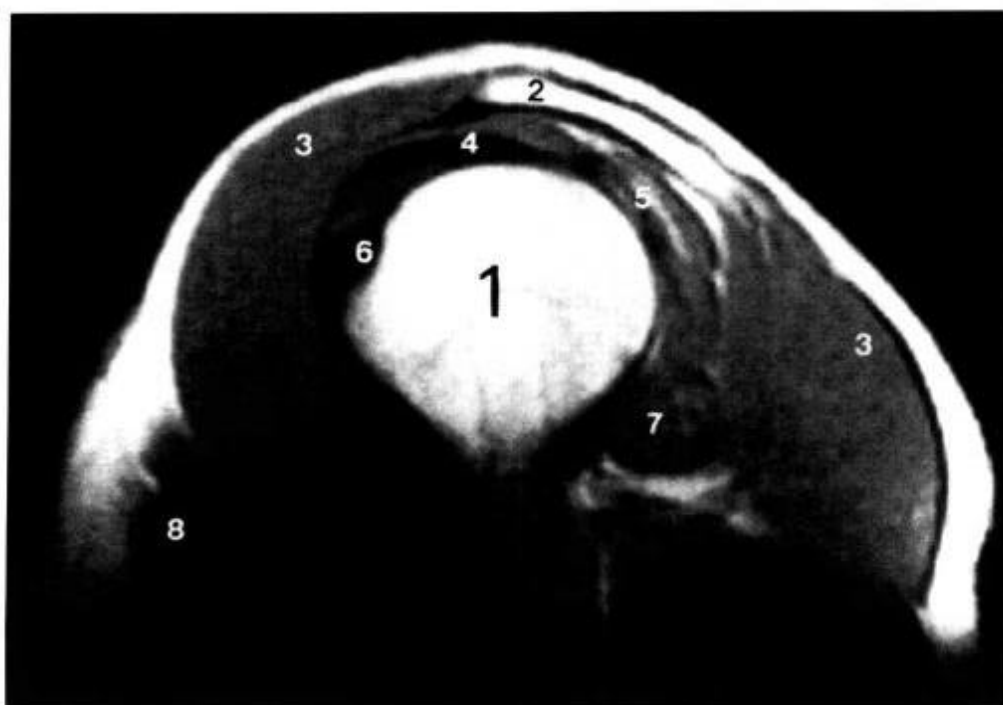

SE 500/20

Shoulder Coil

1. humeral head
2. acromion
3. acromion clavicular joint
4. deltoid muscle
5. supraspinatus muscle and tendon
6. infraspinatus muscle
7. teres minor muscle
8. coracobrachialis muscle

肩线圈

1. 肱骨头
2. 肩峰
3. 肩峰锁骨关节
4. 三角肌
5. 冈上肌和肌腱
6. 冈下肌
7. 小圆肌
8. 喙肱肌



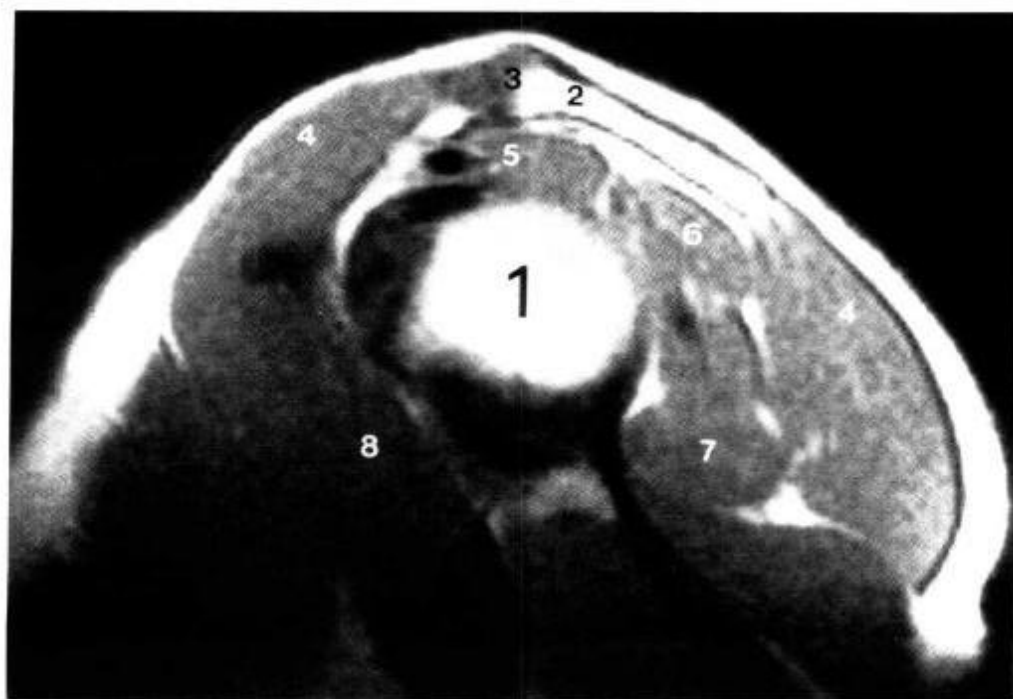

SE 500/20

Shoulder Coil

1. glenoid
2. acromion
3. clavicle
4. coracoid
5. subscapularis muscle
6. coracobrachialis muscle
7. deltoid muscle
8. supraspinatus muscle and tendon
9. infraspinatus muscle
10. teres minor muscle
11. pectoralis major muscle

肩线圈

1. 肩关节盂
2. 肩峰
3. 锁骨
4. 喙突
5. 肩胛下肌
6. 喙肱肌
7. 三角肌
8. 冈上肌和肌腱
9. 冈下肌
10. 小圆肌
11. 胸大肌



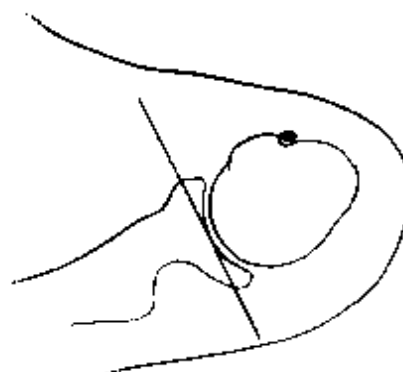

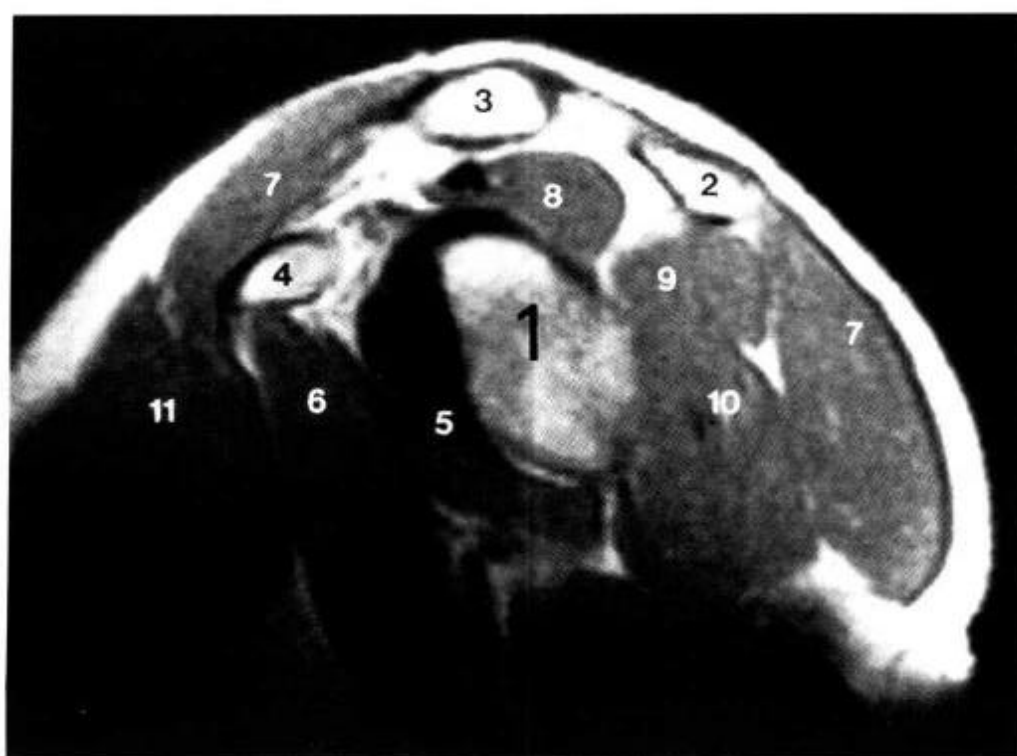

SE 500 /20

Shoulder Coil

1. clavicle
2. coracoid
3. scapular spine
4. supraspinatus muscle
5. subscapularis muscle
6. deltoid muscle
7. infraspinatus muscle
8. pectoralis major muscle
9. pectoralis minor muscle

肩线圈

1. 锁骨
2. 喙突
3. 肩胛冈
4. 冈上肌
5. 肩胛下肌
6. 三角肌
7. 冈下肌
8. 胸大肌
9. 胸小肌



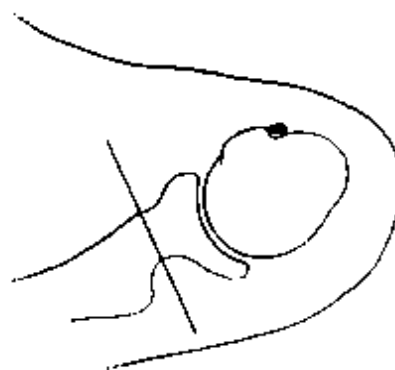

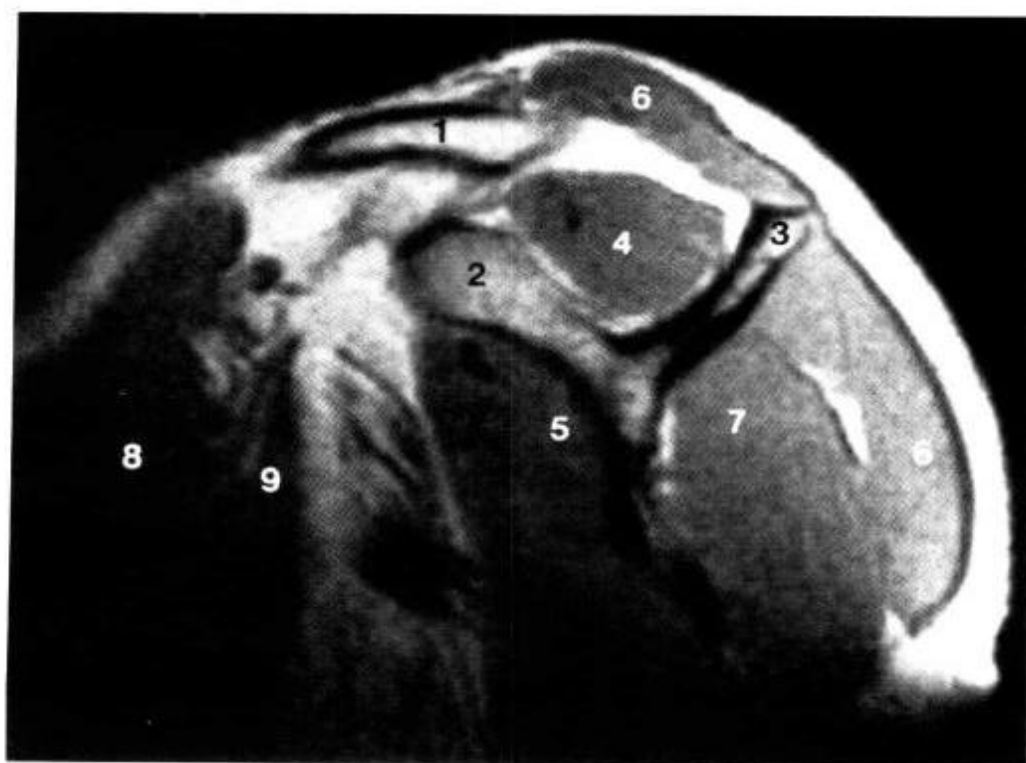

SE 500/20

License Plate Coil

1. humerus
2. deltoid muscle
3. long head of triceps muscle
4. latissimus dorsi and teres major muscles
5. short head of biceps muscle
6. biceps tendon, long head
7. pectoralis major muscle
8. axillary artery and vein, and brachial plexus

执照牌线圈

1. 肱骨
2. 三角肌
3. 三头肌长头
4. 背阔肌和大圆肌
5. 二头肌短头
6. 二头肌腱, 长头
7. 胸大肌
8. 腋动脉和静脉, 臂丛



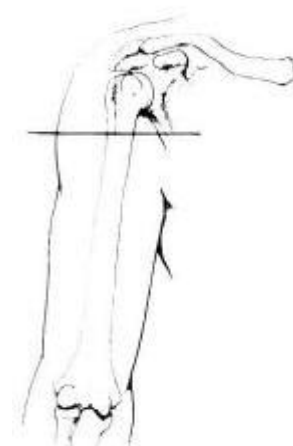

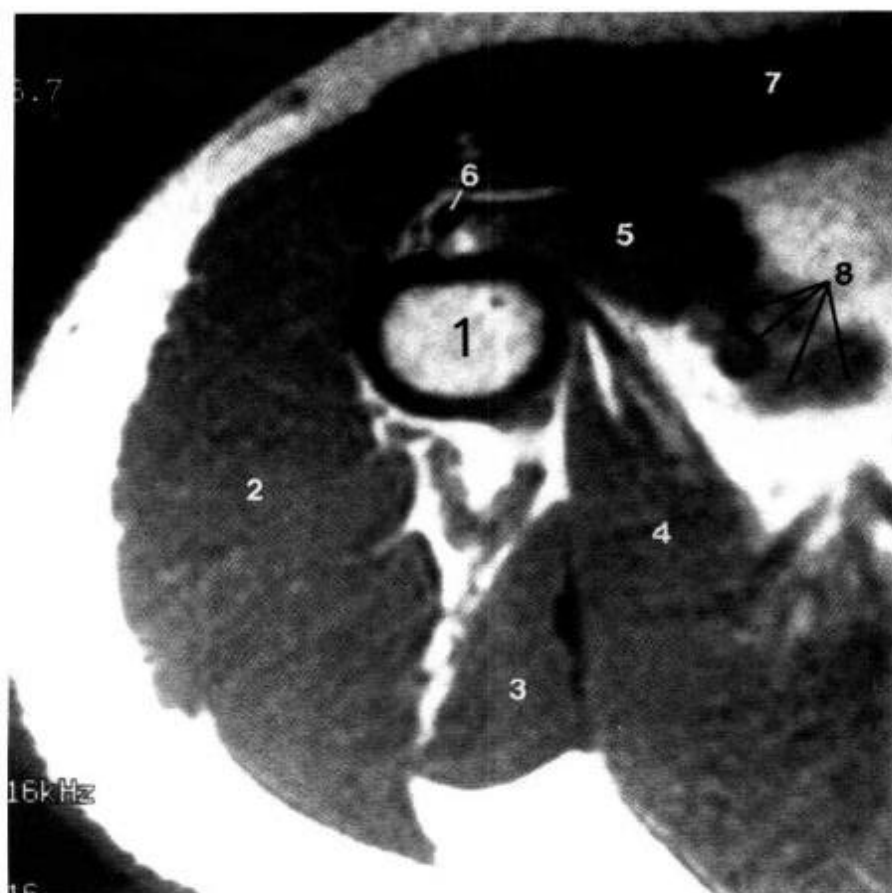

Lateral 外侧

SE 500/11

Medial 内侧

License Plate Coil

1. humerus
2. deltoid muscle
3. triceps muscle, lateral head
4. triceps muscle, long head
5. triceps muscle, medial head
6. coracobrachialis muscle
7. biceps muscle, long head
8. brachial artery and vein, and median and ulnar nerves
9. radial nerve

执照牌线圈

1. 肱骨
2. 三角肌
3. 三头肌, 外侧头
4. 三头肌, 长头
5. 三头肌, 内侧头
6. 喙肱肌
7. 二头肌, 长头
8. 肱动脉和静脉, 正中和尺神经
9. 桡神经



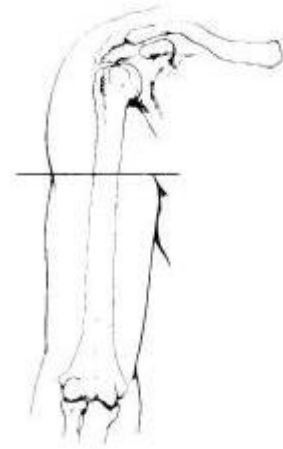

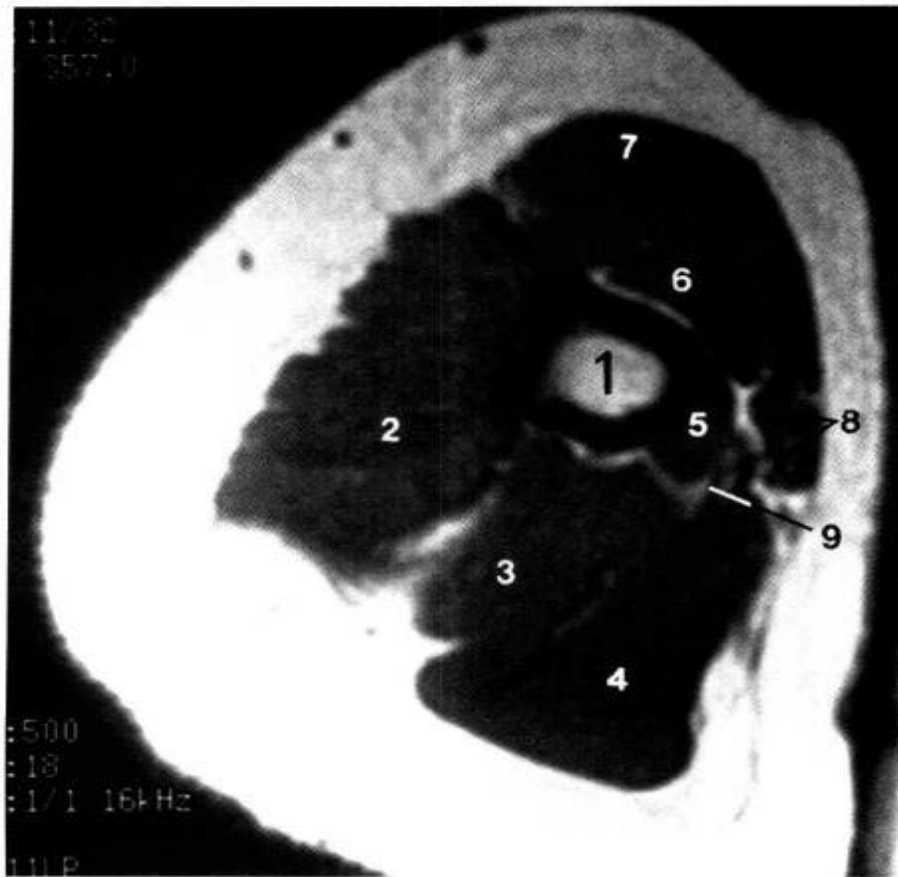

Lateral 外侧

SE 500/18

Medial 内侧

License Plate Coil

1. humerus
2. long and short heads of biceps muscle
3. coracobrachialis muscle
4. brachial artery, vein, median and ulnar nerves
5. radial nerve
6. triceps muscle, medial head
7. triceps muscle, long head
8. triceps muscle, lateral head

执照牌线圈

1. 肱骨
2. 二头肌长头和短头
3. 喙肱肌
4. 肱动脉和静脉, 正中神经和尺神经
5. 桡神经
6. 三头肌, 内侧头
7. 三头肌, 长头
8. 三头肌, 外侧头

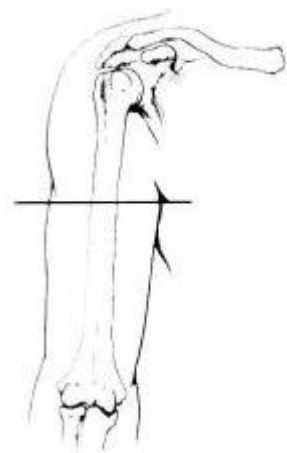

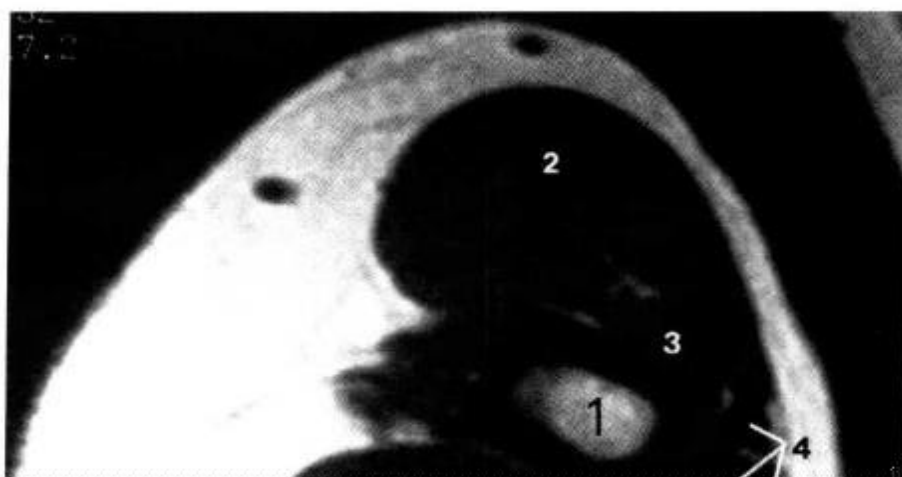

License Plate Coil

1. humerus
2. biceps muscle, long and short heads
3. brachialis muscle
4. basilic vein
5. median nerve
6. ulnar nerve
7. brachial artery
8. triceps muscle, long head
9. triceps muscle, lateral head
10. radial nerve
11. cephalic vein

执照牌线圈

1. 肱骨
2. 二头肌、长头和短头
3. 肱肌
4. 贵要正中静脉
5. 正中神经
6. 尺神经
7. 肱动脉
8. 三头肌、长头
9. 三头肌、外侧头
10. 桡神经
11. 头静脉



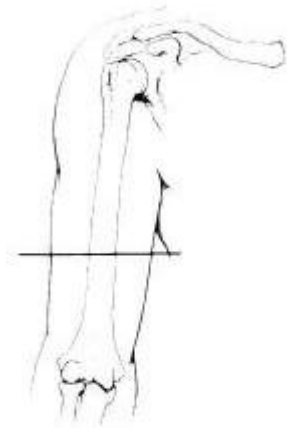

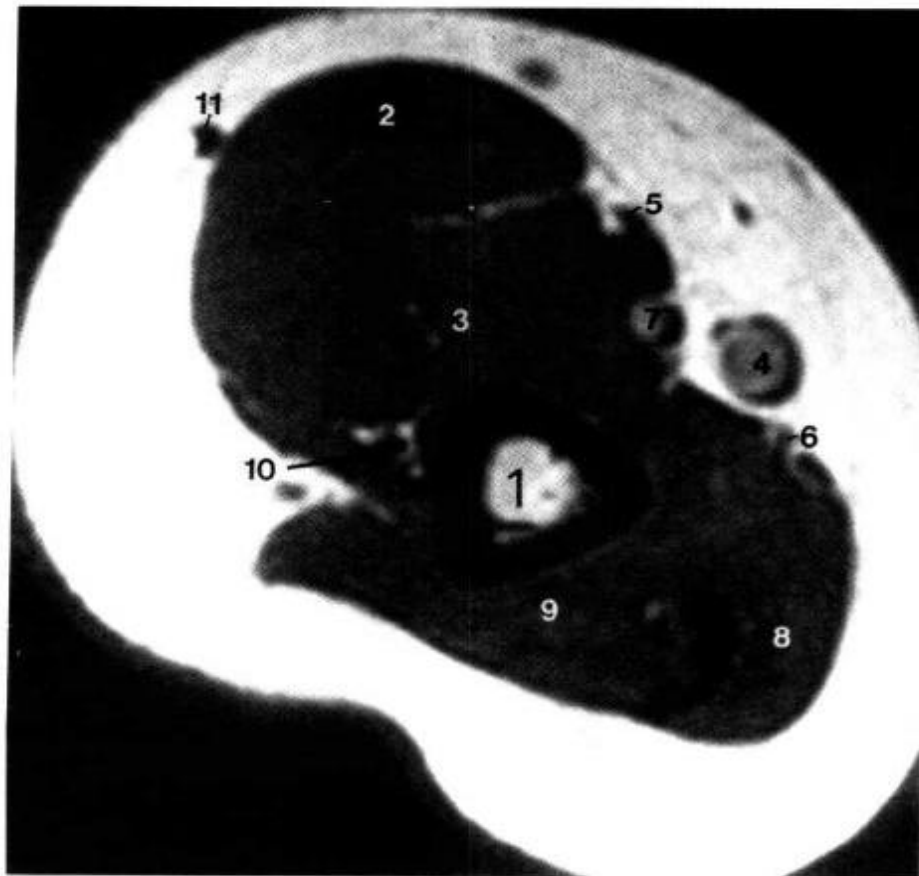

Lateral 外侧

SE 500/18

Medial 内侧

License Plate Coil

1. humerus
2. biceps muscle
3. brachialis muscle
4. basilic vein
5. median nerve
6. ulnar nerve
7. triceps muscle
8. radial nerve

执照牌线圈

1. 肱骨
2. 二头肌
3. 肱肌
4. 贵要正中静脉
5. 正中神经
6. 尺神经
7. 三头肌
8. 桡神经



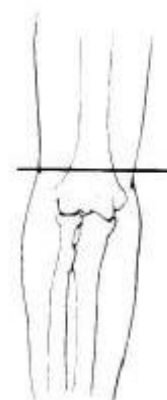

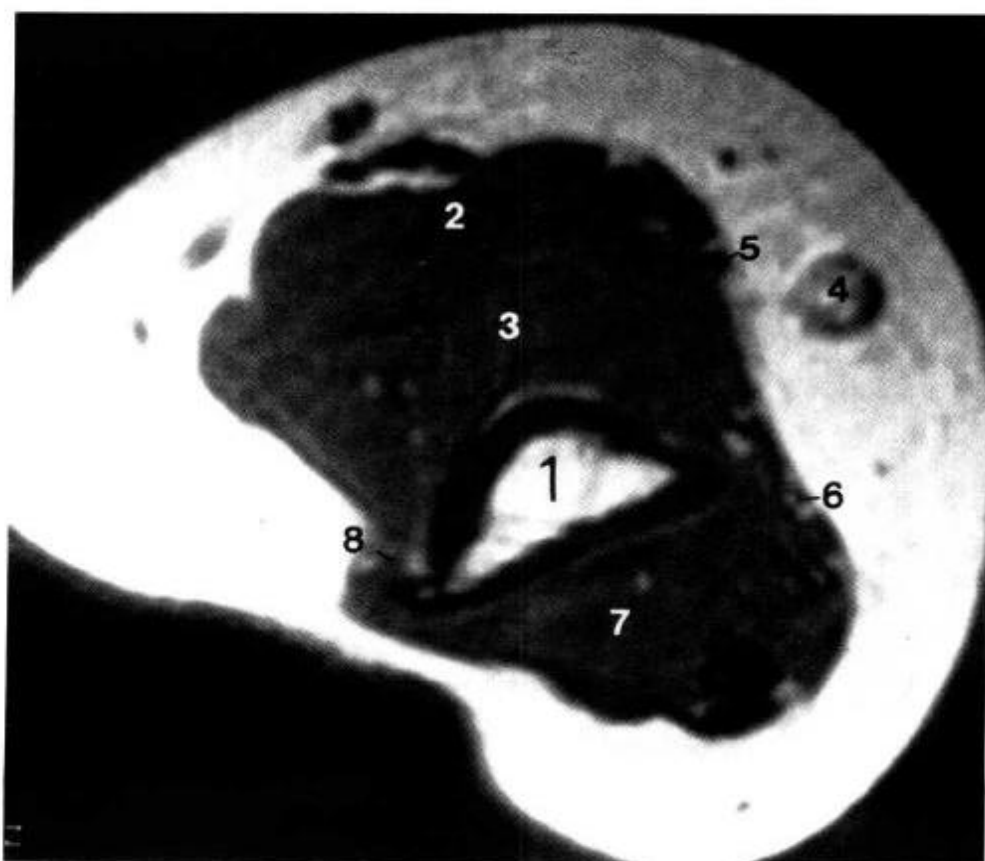

Lateral 外侧

SE 500/18

Medial 内侧

License Plate Coil

1. humerus
2. deltoid muscle
3. biceps muscle
4. triceps muscle
5. posterior fat pad

执照牌线圈

1. 肱骨
2. 三角肌
3. 二头肌
4. 三头肌
5. 后侧脂肪垫



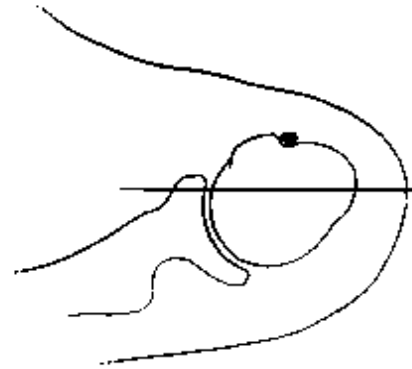

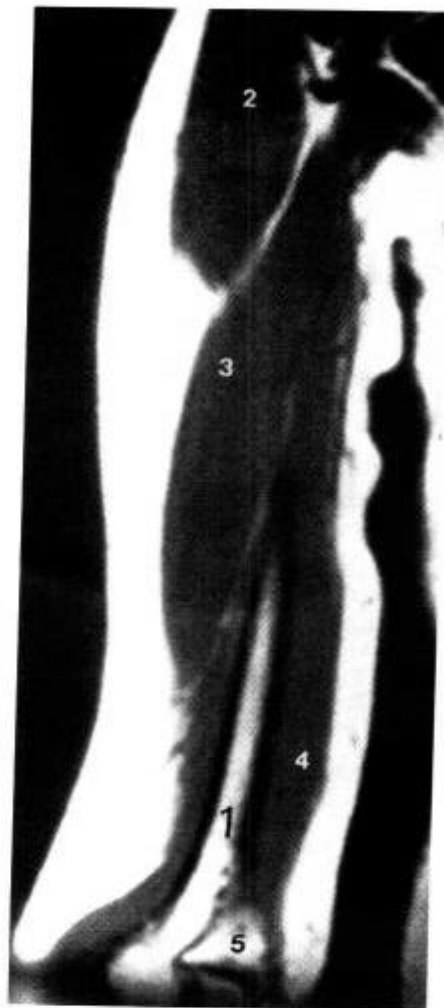

Lateral
外侧

SE 500/11

Medial
内侧

License Plate Coil

1. humerus
2. deltoid muscle
3. biceps muscle
4. brachialis muscle
5. triceps muscle

执照牌线圈

1. 肱骨
2. 三角肌
3. 二头肌
4. 肱肌
5. 三头肌



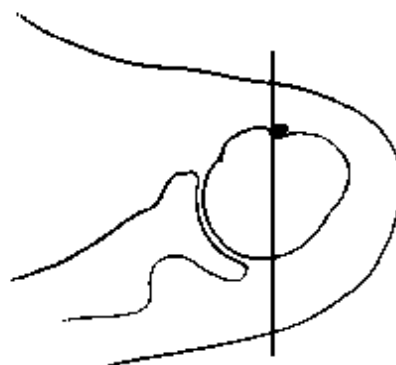

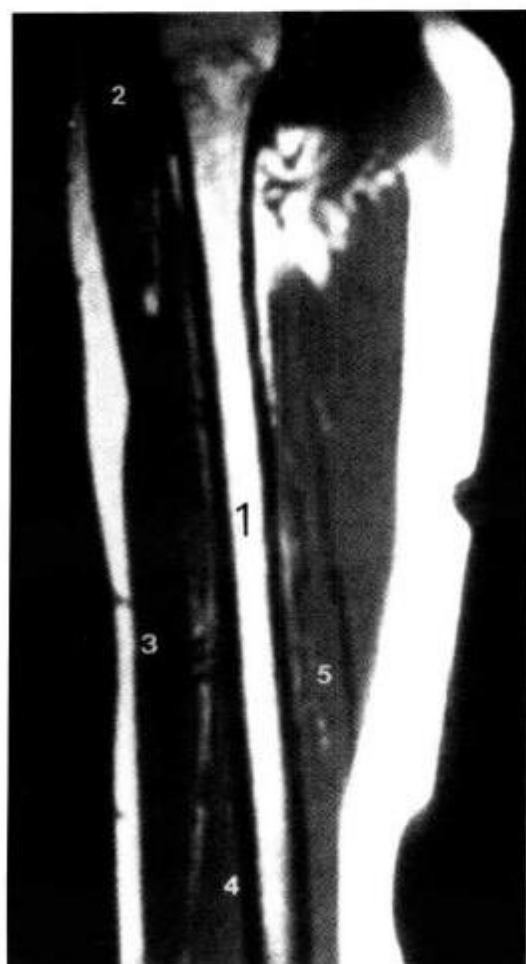

Anterior
外侧

SE 500/18

Posterior
内侧